## An unusual cause of obstructive jaundice

<sup>1</sup>H Hameed, <sup>2</sup>F Sultan, <sup>3</sup>YI Khan, <sup>4</sup>M Hussain, <sup>5</sup>R Azhar

<sup>1</sup>Resident in Medicine; <sup>2</sup>Consultant Physician (Infectious Diseases); <sup>3</sup>Consultant Physician (Gastroenterology); <sup>4</sup>Resident in Pathology; <sup>5</sup>Consultant Pathologist, Department of Medicine, Shaukat Khanum Memorial Cancer Hospital and Research Centre (SKMCH&RC), Lahore, Pakistan

ABSTRACT Cryptococcus neoformans is an opportunistic fungal infection that mainly affects immunocompromised patients with or without HIV and can only be seen infrequently in the immunocompetent host. Presentation can be with pneumonia, meningitis or widely disseminated disease. We report the case of a 65-year-old man who presented with obstructive jaundice and weight loss. He had been evaluated at another institution where surgery was offered to him for a presumed diagnosis of cholangiocarcinoma. Our evaluation revealed disseminated cryptococcal infection for which the patient received fluconazole for six months, which resulted in the resolution of his obstructive jaundice.

**KEYWORDS** Biliary obstruction, *Cryptococcus neoformans*, disseminated fungal infection, immunocompetent, obstructive jaundice

**Published online September 2009** 

Correspondence to H Hameed, Department of Internal Medicine, Shaukat Khanum Memorial Cancer Hospital and Research Centre, Lahore, Pakistan

tel. +92 42 518 0725 fax. +92 42 518 0754 e-mail hameed142@gmail.com

**DECLARATION OF INTERESTS** No conflict of interests declared.

## **CASE REPORT**

A 65-year-old man presented with a three-month history of progressively worsening jaundice associated with pruritus, clay-coloured stools, dark-coloured urine and weight loss of 15 kg over this period. His medical history was unremarkable for recurrent infection and exposure to pigeons (see Discussion, below). Clinical examination showed deep jaundice and an enlarged liver. Baseline investigations showed obstructive jaundice with a serum bilirubin level of 10 mg/dl (upper limit of normal I mg/dl) and serum alkaline phosphatase of 630 U/I (upper limit of normal 150 U/I). The patient's full blood count, globulin and albumin levels were normal. Pulmonary nodules were seen on his chest X-ray. A computed tomography (CT) scan of the chest, abdomen and pelvis showed calcified lung nodules, nodes in the porta hepatis causing biliary obstruction and consequent intrahepatic cholestasis and nodes in the root of the mesentery (Figure 1).

After a review of these investigations, the patient underwent endoscopic retrograde cholangiopancreatography (ERCP), where common bile duct and common hepatic duct stricture extending into the right system were noted (Figure 2). Brushings were obtained at the time of this procedure, and a plastic stent was inserted. A presumptive diagnosis of Klatskin tumour was made, but the brushings showed no evidence of malignancy. Hence a CT-guided fine needle aspiration (FNA) of a pulmonary nodule was performed. The aspirate showed granulomatous inflammation, clusters of yeast cells and no malignant cells (Figure 3). This specimen was smearand culture-negative for Mycobacterium tuberculosis. The serum cryptococcal antigen and human immunodeficiency virus (HIV) status were checked: the patient tested negative for both. Nevertheless a diagnosis of disseminated fungal (cryptococcal) infection was made

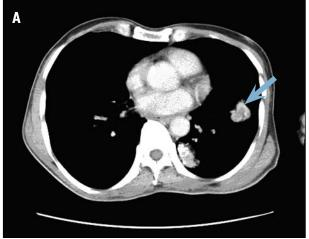

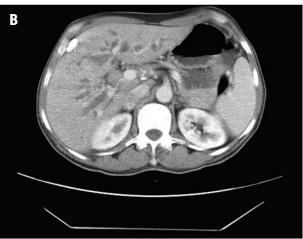

FIGURE 1 CT scans of the chest (A) and abdomen (B) showing calcified lung nodules (indicated by arrow), nodes in the porta hepatis causing biliary obstruction and consequent intrahepatic cholestasis and nodes in the root of the mesentery of a 65-year-old male with a three-month history of progressively worsening jaundice associated with pruritus, clay-coloured stools, dark-coloured urine and weight loss of 15 kg.

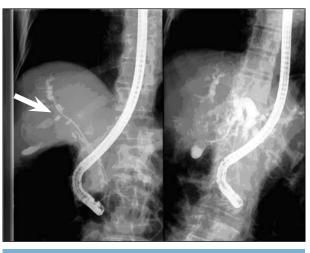

FIGURE 2 Endoscopic retrograde cholangiopancreatography image showing multiple skip strictures of the intrahepatic biliary ducts (indicated by arrow), particularly in the right lobe, giving a beaded appearance and dilated intrahepatic duct of the left lobe up to the confluence. Note the opacification of the partially contracted gall bladder, the faintly opacified, normal-appearing cystic and common bile ducts and plaque-like calcification along the right lobe of the liver.

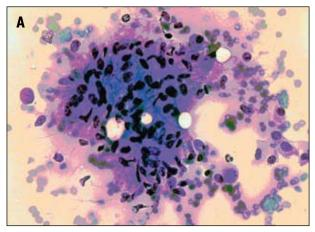



**FIGURE 3** The aspirate from a CT-guided fine needle aspiration of a pulmonary nodule showed granulomatous inflammation, clusters of yeast cells but no malignant cells. This specimen was smear- and culture-negative for *Mycobacterium tuberculosis*. A presumptive diagnosis of *C. neoformans* was made. (A) Giemsa air-dried stain, x40. (B) Alcohol-fixed Papanicolaou stain, x40.

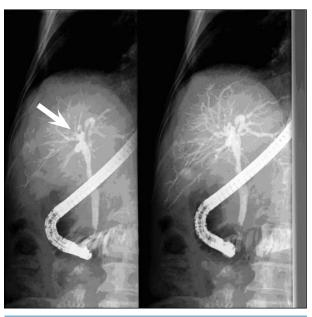

FIGURE 4 Three-month follow-up ERCP, after treatment with fluconazole for an anticipated disseminated fungal (cryptococcal) infection, showing a resolution of the biliary stricture (indicated by arrow). The stent was removed, and at a three-month follow-up CT scan (not shown) the pulmonary nodules had decreased in size and the hilar lymphadenopathy had disappeared, but a lumbar mass was still present.

and the patient was started on fluconazole 400 mg once daily. On treatment, his appetite improved, he regained his weight and his liver function tests and serum biochemistry improved. A three-month follow-up ERCP revealed the resolution of the bilary stricture, and the stent was removed (Figure 4). A three-month follow-up CT scan revealed a decrease in size of the pulmonary nodules and the disappearance of the hilar lymphadenopathy, but a lumbar mass was seen. Treatment continued for six months, and a further follow-up CT scan revealed static pulmonary nodules and no interval change in the other systems.

## DISCUSSION

A presentation of painless, progressive obstructive jaundice associated with weight loss in a 65-year-old man prompts a diagnosis of either cholangiocarcinoma or carcinoma of the pancreatic head unless proven otherwise. The mean age of patients presenting with pancreatic cancer is 55–65 years. <sup>1-2</sup> *Cryptococcus* infection presenting as obstructive jaundice is a rare clinical entity.<sup>3-4</sup>

C. neoformans is a ubiquitous organism found in mammal and bird faeces, particularly in pigeon droppings.<sup>3</sup> It is present in two forms, either as Cryptococcal neoformans var. neoformans or Cryptococcal neoformans var. gattii. C. neoformans var. neoformans consists of serotypes A and D, which cause disease in patients with immune suppression, while C. neoformans var. gattii consists of serotypes B and C, which may cause disease in normal

hosts. *C. neoformans var. gattii* infection can exist as a harmless colonisation of the airways but may also cause meningitis or be disseminated, most often affecting the lung, brain, skin and prostate. The medullary cavity of bones is somewhat less commonly involved. Other, even less common sites are the myocardium, retina, liver, peritoneum, kidney, adrenal glands and muscles.<sup>5</sup> Those individuals most susceptible to infection are patients with T cell deficiencies.<sup>6</sup>

We could find only nine cases in the reported literature of cryptococcal infection with hepatitis or cholangitis with cholecystitis as the initial manifestation.7-12 Laparotomy was reported as being performed in four cases as there was a clinical suspicion of an acute abdomen. To date, the only two reported cases we could find presenting as 'hepatitis' were associated with an immunocompromised status. A preliminary diagnosis of cryptococcal infection is made by an identification of the yeast in a compatible clinical setting. Definitive diagnosis is confirmed by culture, most often from the cerebrospinal fluid or blood. Serum cryptococcal antigen has a sensitivity of 90% in cryptococcosis.13 However, there are case reports of negative serum cryptococcal antigen in disseminated cryptococcosis.14 A culture of bile can also be helpful in the diagnosis of cryptococcal cholangitis, and one recent case report particularly emphasises the usefulness of bile culture for the diagnosis of cryptococcosis.<sup>3</sup>

The most sensitive diagnostic modality in suspected biliopancreatic diseases is ERCP.15 Endoscopic retrograde cholangiopancreatography is not only diagnostic but also offers therapeutic advantage with stent placement and release of obstruction.16 In cryptococcal cholangitis the cholangiogram mimics primary sclerosing cholangitis.3 Radiological investigation can be of help in diagnosing cryptococcal cholangitis, particularly magnetic resonance (MR) imaging. The intra- and extrahepatic biliary dilatations and contours of the bile duct are more accurately defined by TI- and T2-weighted images of MR.17 There are no definitive guidelines for the management of cryptococcal infection in an immunocompetent host. We followed guidelines published by the Infectious Diseases Society of America for the management of cryptococcal disease.18

Our case of disseminated cryptococcosis in an HIVnegative (presumed immunocompetent) host presented a unique diagnostic challenge with the involvement of the biliary system, abdominal lymph nodes and lungs.

## **REFERENCES**

- Waris M, Ayyaz M, Majid HJ et al. Presentation of cancer of the gallbladder at Mayo Hospital, Lahore. Ann K E Med Coll 2000; 2:183-5
- 2 Gondal KM, Mirza SM, Hanif F et al. Carcinoma gall bladder our experience. Ann K E Med Coll 1999; 5:104–6.
- 3 Nara S, Sano T, Ojima H et al. Liver cryptococcosis manifesting as obstructive jaundice in a young immunocompetent man: report of a case. Surg Today 2008; 38:271–4.
- 4 Mitchell TG, Perfect JR. Cryptococcosis in the era of AIDS: 100 years after the discovery of *Cryptococcus neoformans*. Clin Microbiol Rev 1995; 8:515–48.
- 5 Lewis JL, Rabinovich S. The wide spectrum of cryptococcal infections. *Am J Med* 1972; 53:315–22.
- 6 Kwon-Chung KJ. Cryptococcosis. In: Kwon-Chung KJ, Bennett JE, editors. Medical mycology. Philadelphia: Lea & Febiger; 1992. p. 397–446.
- 7 Lin JI, Kabir MA, Tseng HC et al. Hepatobiliary dysfunction as the initial manifestation of disseminated cryptococcosis. J Clin Gastroenterol 1999; 28:273–5.
- 8 Kim JS, Choi BI, Han MC. Cryptococcal cholangiohepatitis with intraductal cryptococcoma. *Am J Roentgenol* 1994; 163:995–6.
- 9 Lefton HB, Farmer RG, Buchwald R et al. Cryptococcal hepatitis mimicking primary sclerosing cholangitis. A case report. Gastroenterology 1974; 67:511–5.
- 10 Gollan JL, Davidson GP, Anderson K et al. Visceral cryptococcosis without central nervous system or pulmonary involvement: presentation as hepatitis. Med J Aust 1972; 1:469–71.

- II Goenka MK, Mehata S, Yachha SK et al. Hepatic involvement culminating in cirrhosis in a child with disseminated cryptococcosis. | Clin Gastroenterol 1995; 20:57–60.
- 12 Bucuvalas JC, Bove KE, Kaufman RA et al. Cholangitis associated with Cryptococcus neoformans. Gastroenterology 1985; 88:1055–9.
- 13 Antinori S, Radice A, Galimberti L. The role of cryptococcal antigen assay in diagnosis and monitoring of cryptococcal meningitis. J Clin Microbiol 2005; 43:5828–9.
- 14 Tintelnot K, Adler S, Bergmann F et al. Case reports. Disseminated cryptococcoses without cryptococcal antigen detection. Mycoses 2000; 43:203–7.
- 15 Pasanen PA, Partanen KP, Pikkarainen PH et al. A comparison of ultrasound, computed tomography and endoscopic retrograde cholangiopancreatography in the differential diagnosis of benign and malignant jaundice and cholestasis. Eur J Surg 1993; 159:23–9.
- 16 Adler DG, Baron TH, Davila RE et al. ASGE guideline: the role of ERCP in diseases of the biliary tract and the pancreas. Gastrointest Endosc 2005; 62:1–8.
- 17 Das CJ, Pangtey GS, Hari S et al. Biliary cryptococcosis in a child: MR imaging findings. Pediatr Radiol 2006; 36:877–80.
- 18 Saag MS, Graybill RJ, Larsen RA et al. Practice guidelines for the management of cryptococcal disease. Clin Infect Dis 2000; 30:710–8.